CHALLA NAGARITHISH 16/07/2022 13:44:31

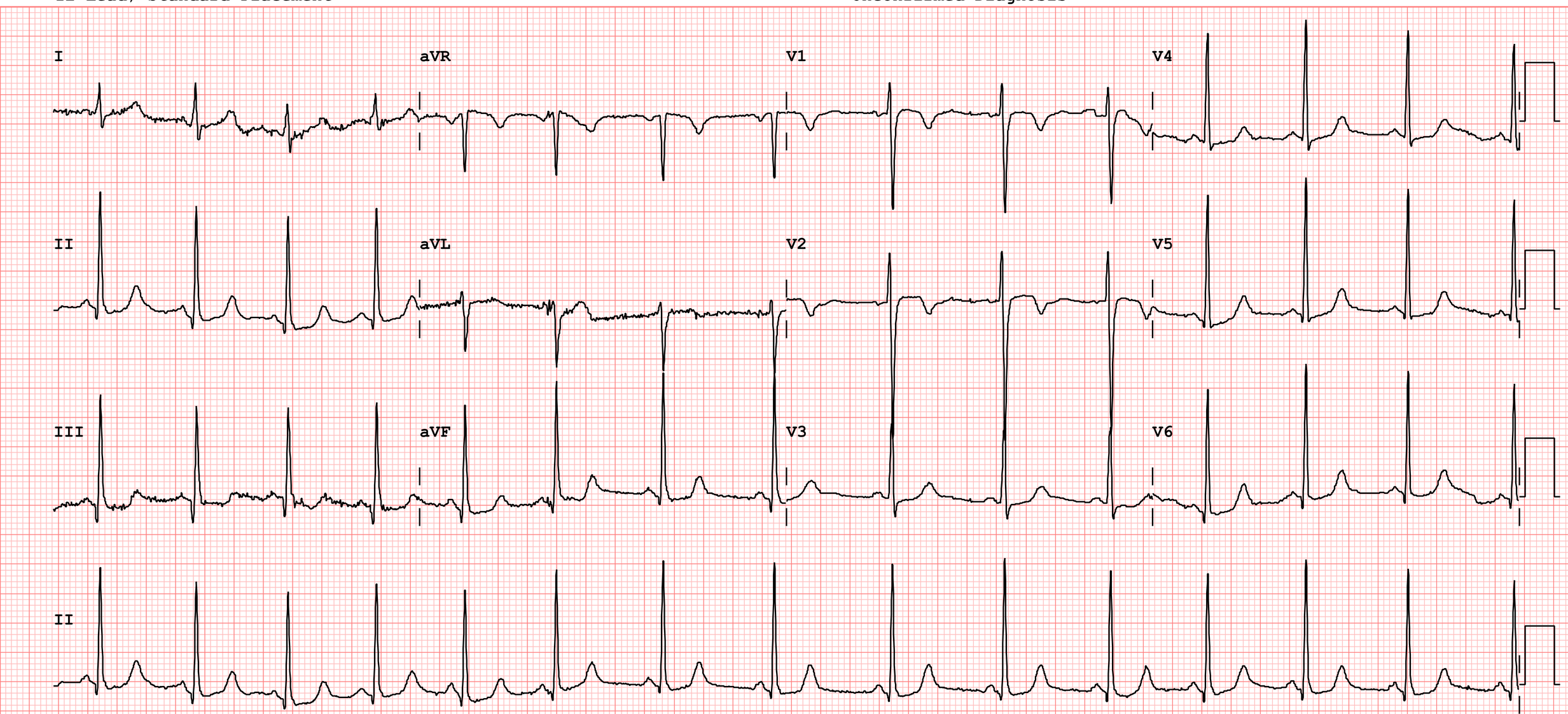
11 Years Male SRINIVASA HEART CENTRE,HNK,WGL.

Rate	86
RR	698
PR	105
QRSD	85
QT	364
QTcB	436
QTcF	410
--AXIS--	
P	62
QRS	83
T	49

. ---------- PEDIATRIC ECG INTERPRETATION ----------
. SINUS RHYTHM.....normal P axis, V-rate 62-130
. ATRIAL PREMATURE COMPLEX.....SV complex w/ short R-R interval
. BASELINE WANDER IN LEAD(S) V4,V6

- OTHERWISE NORMAL ECG -

12 Lead; Standard Placement Unconfirmed Diagnosis



Device: Speed: 25 mm/sec Limb: 10 mm/mV Chest: 10.0 mm/mV F 60~ 0.15-150 Hz 100B CL P?